APPROACH TO AN ADULT WITH A LATERAL NECK MASS

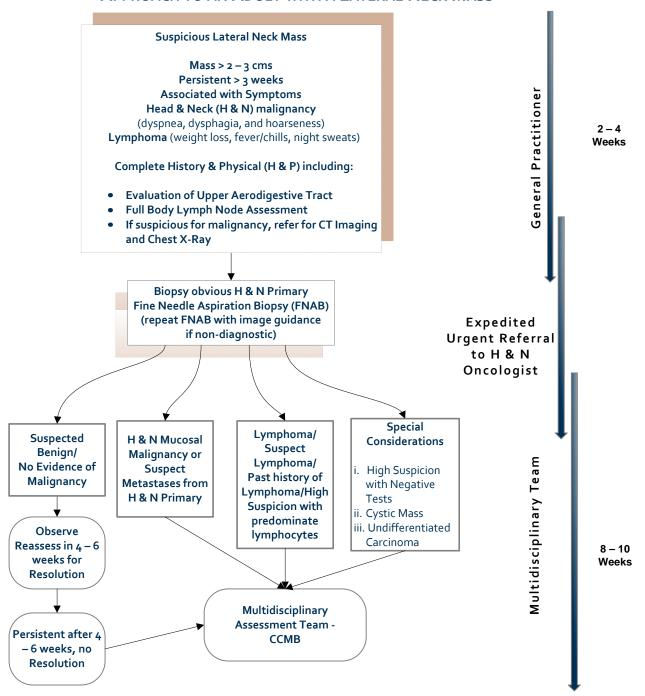

NOTES

Clinical Examination:

- 1. History upper aerodigistive tract symptoms; constitutional symptoms; risk factors
- 2. Physical exam cranial nerve exam; otoscopy; upper aero digestive tract; neck palpation including lymph node palpation above and below the clavicle.
- 3. Fiberoptic Nasendoscopy
- 4. FNAB
- 5. When referring, include all relevant physical findings.
- 6. Referral to occur if multiple lymph node groups are involved.

Indications for Open biopsy*:

- i. Most cases of lymphoma
- ii. Further evaluation of undifferentiated malignancy
- iii. Cystic neck mass with no obvious primary
- iv. Non diagnostic FNAB (following 2nd biopsy under image guidance)
- v. Patient's condition indicates high suspicion for malignancy with negative investigations
- * May be done in conjunction with EUA and panendoscopy in selected instances. Biopsy performed by or in consultation with member of multidisciplinary team

Special Considerations:

- i. Patients with known HIV, solid organ transplant, autoimmune disease, significant lymphadenopathy/splenomegaly, past history of lymphoma
- ii. Presence of lymphocytes is a red flag for Lymphoma